



Homi Bhabha Cancer Hospital & Research Centre, Muzaffarpur



A Grant-in-Aid Institute of Department of Atomic Energy, Govt. of India.

19F2023/001280

Virendra Pandit

W/56/C - GASTROINST.(A)



PT NAME → VIRENDRA PANDIT

AGE → 56/YEARS

SEX → MALE

DATE

19/4/2023

(UGI ENDOSCOPY)
+ Biopsy



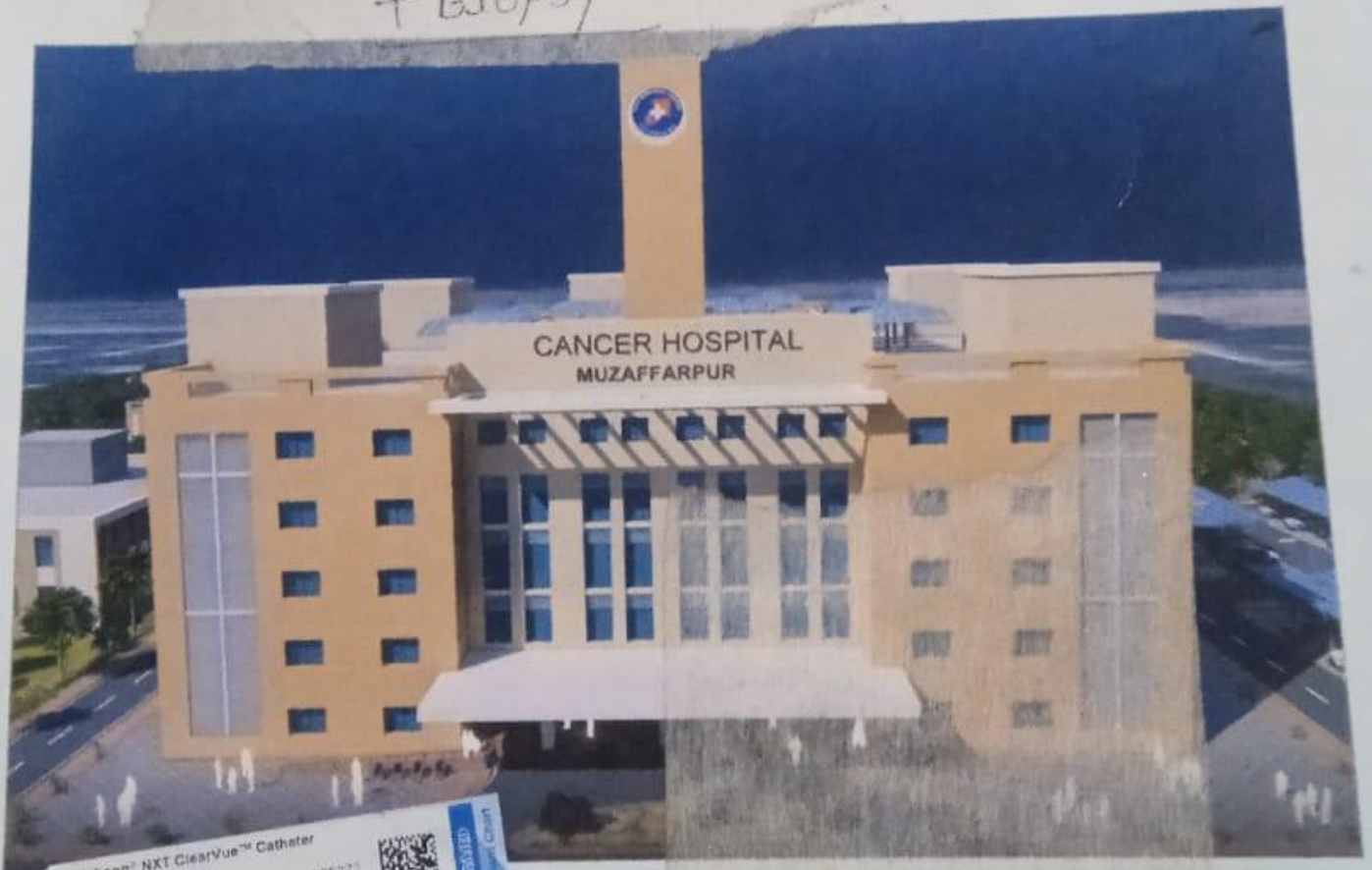

Groshong[®] NXT ClearVue[™] Catheter

7655405
REGP4442
2025-05-31

(01)06801741036272
(17)250531
(10)RE3P4442



जल्द पहचान होने पर कैंसर ठीक हो सकता है।

CLINICAL NOTES AND MANAGEMENT PLAN
 (For Clinician's Use Only)

DATE/TIME
 19/05/23
 11:00am

BT Note

Under accepted condition O1@PRBC is transfused. In case of ADR - Stop BT and give 1mg. Amil 1mg IV stat and call for + 1mg. Hydrocort 100mg IV stat Doc on Duty. Details: -

B. bag no: 2706 B. group: O+ve
 Sig no: 92M/8183 DO call: 25/4/23
 DO Exp: 05/6/23 BT start: 11:15am finish!

[Signature]

MO - 94
 19/05/23

Δ: 19 stomach

Hb → 7.6
 No⁺ → 132

Picc not done

Adv:

→ Picc insertion & counselling

met Sitender
 Poothar

R/N after above

K1

[Signature]

CASE NO.

CLINICAL NOTES AND MANAGEMENT PLAN
(For Clinician's Use Only)

FOCUS NOTES
(For Nurse's Use Only)

DATE/TIME

~~MO~~

~~22/05/13~~

~~PS-2~~

A Ca stomach.

PICC line inserted
PS-2

P/V C - CBC

~~MO-18~~
~~25/05/13~~

A Ca stomach
CBC - OK
PS-2

- ① Give E_1 (DOP) as per protocol
- ② Ib Mesgestrol 40 BD
- ③ TS Naxcedol PO BD.

Plan: 06/06/13 C CBC
PFT, LFT, SB.



Patient Name	VIRENDRA PANDIT 56Y/M	Age	0Yr
Patient ID	4112	Sex	Male
Referral Dr	TMC(19F2023/001280)	Report Date	13 May 2023
Study Date	13 May 2023	Time	1:23pm
Time	12:16pm		

Three phase CT Scan Whole Abdomen

Technique: Volume scan of the whole abdomen was made from xiphisternum to pubis before and after administration of IV Contrast in arterial, venous and portovenous phase.

Findings:

Heterogeneously enhancing irregular wall thickening is seen involving lesser curvature of stomach with maximum thickness measuring approx. 1.3 cm.

Mild to moderate fecal loading of colon is seen.

Bilateral moderate to large hydroceles.

Liver is normal in size. Heterogeneously hypoenhancing ill defined couple of lesions are seen in left lobe of liver, largest measuring approx. 1.2 x 2.0 cm in subcapsular location in segment II of liver. The intrahepatic biliary radicles are normal.

Arterial phase -

Normal calibre abdominal aorta.

The celiac trunk and its branches are unremarkable.

SMA, inferior mesenteric artery and their branches reveal no abnormality.

Bilateral renal arteries are normal in course and calibre.

Portovenous phase

The splenic, superior mesenteric and portal veins are well opacified and are essentially normal in course and calibre. No significant collateral seen

Delayed phases

Hepatic vein and IVC are normal.

There is no evidence of vascular invasion or encasement.



GB is partially distended . No radio-opaque calculus is seen .

CBD is not dilated.

Pancreas is normal in size and density. No calcification, mass or peripancreatic fluid collection seen. The pancreatic duct is not dilated.

Spleen is normal in size and density.

Both adrenals appear normal in size and shape.

Both kidneys are normal in size, position and attenuation. On administration of IV contrast, Both kidneys show prompt cortical enhancement and excretion of contrast. No calculus or caliectasis seen.

Large and small bowel loops are normal in calibre and wall thickness.

Ureters are not dilated. The vesico-ureteric junction appears normal.

There is no mass or lymphadenopathy seen in the retro peritoneum.

No free fluid is seen in the peritoneal cavity.

The bladder is normal.

Mild peribronchial wall thickening is seen involving bronchi of right middle lobe.

Subsegmental atelectatic changes are seen involving right middle lobe.

Impression:

- Findings are likely suggestive of carcinoma of stomach involving lesser curvature with metastases in left lobe of liver.

Suggested clinical correlation.

Nichat.

Dr Vaibhav Nichat



HOMI BHABHA CANCER HOSPITAL & RESEARCH CENTRE, MUZAFFARPUR
(A UNIT OF TATA MEMORIAL CENTRE)

ORIGINAL



DK No.

67933

REVISED MEMO CREDIT

Sales No: 11,069.00
Case No: 19F2023/0012

Revised Memo Date: 24/05/2023
Credit/Indent Details: 230523/015

Revised Sales Memo Number: 76199

Store: ARC

Org memo: DA0075420

Org dt: 23/05/2023

Patient Name: VIRENDRA PANDIT

ARUNSH

#	DESCRIPTION :	BATCHNO	EXP. DATE	MEGNAME	QTY	PRICE	AMOUNT
1	ZYTAX * 20 MG -RTU	NN1533A	30/10/2023	ZYDUS	3.00	346.92	1,040.76
2	LEUTERO 50 MG INJ	OI23006	31/12/2024	HETE	8.00	38.37	306.96
3	OXITAN 100MG INJ RTU	87230114BB	28/02/2025	FK	1.00	628.43	628.43
4	PALNOX 0.25MG INJ	BSC07010A	30/06/2024	GLEN	1.00	36.75	36.75
5	PAN 40 MG INJ	23590048	28/02/2025	ALKEM	1.00	17.64	17.64
6	DECMAX 8MG 1*8 TAB	DMTIB2214G	30/08/2025	GETWELL	1.00	20.94	20.94
7	VE-DEXA 4 MG/ML INJ 1*2 ML	D2JO011A	30/09/2024	VENUS	1.00	4.24	4.24
8	ENDACE 40MG 1*10 TAB	TMGAA1222	30/11/2024	SAMARTH	3.00	129.10	387.30
9	NARCODOL 1*10 TAB	234AM49	30/12/2024	SOMATICO	2.00	42.34	84.68
10	PICC PACK	KT-86	30/07/2027	MEDIKIT	1.00	40.57	40.57

Not valid for reimbursement

For Homi Bhabha Cancer Hospital,
Director.

Rates are inclusive of GST

Total Amount: 4,473.39
Concession: 0.00
Service: 4,473.39

Rs. FOUR THOUSAND FOUR HUNDRED SEVENTY-THREE ONLY Net Amount : 4,473.39
Original Memo Is To Be Treated As Cancelled

License no- UP65200000001 FORM 20, UP65210000001 FORM 21, NDPS License no-137/2020-21

101K



HOMI BHABHA CANCER HOSPITAL & RESEARCH CENTRE, MUZAFFARPUR
(A UNIT OF TATA MEMORIAL CENTRE)

ORIGINAL



DK No.

67934

#	DESCRIPTION :	BATCHNO	EXP. DATE	MEGNAME	QTY	PRICE	AMOUNT
11	PUMP INFUSIOR LV S-7-12 SET ML	23H020	28-02-2026	BAXTER	1.00	1,905.12	1,905.12

Not valid for reimbursement

For Homi Bhabha Cancer Hospital,
Director.

Rates are inclusive of GST

Total Amount: 4,473.39
Concession: 0.00
Service: 4,473.39

Rs. FOUR THOUSAND FOUR HUNDRED SEVENTY-THREE ONLY Net Amount : 4,473.39
Original Memo Is To Be Treated As Cancelled

शेवा मे

INDIAN TRUST FOR SOCIAL
EMPOWERMENT (Reg No- 06/2018)

विषय :- आर्थिक सहायता प्रदान हेतु .

महोदय निवेदन है कि मेरा नाम विरेन्द्र
पंडित है, और मैं LIVER CANCER से
पिरीत हूँ। मेरे इलाज का खर्च
1.500000 है, मेरी आर्थिक स्थिति काफी
कमजोर होने के कारण मैं TRUST से
आर्थिक मदद प्रदान करने का निवेदन
करता हूँ। अभी मेरा CHEMOTHERAPY
चल रहा है, जिससे मुझे आर्थिक मदद
की सहायता प्रदान करने की कृपा दी जाए।

ता० - 23/05/2023

नाम :- विरेन्द्र पंडित

